

### Editors-in-Chief

Fikret Çelebi, PhD, Professor of Veterinary Physiology; Head of Department of Veterinary, Atatürk University, TURKEY; (Avesis; Scopus; Publons; ORCID ID; Email: fncelebi@atauni.edu.tr)

Daryoush Babazadeh, DVM, DVSc, PhD of Poultry Diseases, Shiraz University, Shiraz, IRAN; Head of Aria Veterinary Hospital, IRAN; (Scopus; ORCID ID; Publons; Full Member of WAME; Member of IAVE; Email: daryoush.babazadeh@shirazu.ac.ir)

#### Managing Editor

Alireza Sadeghi, DVM, Faculty of Veterinary Medicine, Tabriz Branch, Islamic Azad University, Tabriz, IRAN; Emails: alireza\_sadeghi@science-line.com; alirezavet86@gmail.com

#### Associate Editors

Ashraf Fathy Said Awad, PhD, Genetic Engineering, Animal Wealth Development Department, Faculty of Veterinary Medicine, Zagazig University, EGYPT

Moharram Fouad El-Bassiony, Associate Professor of Animal Physiology, Animal and Poultry Physiology Department, Desert Research Center, www.drc.gov.eg; PhD, Faculty of Agriculture, Cairo Univ., Cairo, EGYPT

Saeid Chekani Azar, PhD, Animal Physiology; Faculty of Veterinary Medicine, Atatürk University, Erzurum, TURKEY

Thandavan Arthanari Kannan, PhD, Full professor, Centre for Stem Cell Research and Regenerative Medicine Madras Veterinary College Tamil Nadu Veterinary and Animal Sciences University Chennai-600007, INDIA

Nefise Kandemir, MD, PhD, Department of Medical Genetics, Erciyes University, Kayseri, TURKEY

### Language Editors

Atena Attaran; PhD in TEFL, Ferdowsi University of Mashhad, Mashhad, IRAN

### Statistical Editor

Daryoush Babazadeh, PhD, Shiraz University, Shiraz, IRAN

### **Technical Editor**

Pouria Ahmadi Simab, DVM, Faculty of Veterinary Medicine, Sanandaj Branch, Islamic Azad University, Sanandaj, IRAN

### **Editorial Team**

Abrham Ayele, DVM, MSc, Assistant Professor Department of Paraclinical Studies College of Veterinary Medicine and Animal Sciences University of Gondar, ETHIOPIA

AKM Mostafa Anower, PhD, Dept. of Microbiology and Public Health, Faculty of Anim Sci. Vet. Med., Patuakhali Science & Technology University, BANGLADESH

Ali Olfati, PhD. Department of Animal Science, Faculty of Agriculture, Tabriz, IRAN

Alper Başa, Department of Surgery, Experimental Analysis, Faculty of Veterinary Medicine, Firat University, Elazig, TURKEY

Alvaro Faccini-Martinez, Ph.D., Tropical Medicine, University of Texas Medical Branch, Texas, USA

Arman Moshaveri, DVM, Faculty of Veterinary Medicine, Karaj Branch, Islamic Azad University, Karaj, IRAN

Ashraf M. Abu-Seida, PhD. Professor of Surgery, Anesthesiology & Radiology, Faculty of Veterinary Medicine, Cairo University, EGYPT

Carlos Daniel Gornatti Churria, Med. Vet., Dr. Cs. Vet., Lecturer; Cátedra de Patología de Aves y Pilíferos, Facultad de Ciencias Veterinarias, Calle 60y 118 s/n, Universidad Nacional de La Plata, Pcia. Bs. As., **ARGENTINA** 

Elham Fadl Abd El Hamed El Sergany, BSc, PhD, Microbiology (Bacteriology- immunology), Anaerobic Bacteria Department in VSVRI, EGYPT

Elizabeth Breininger, Cátedra de Química Biológica, Instituto de Investigación y Tecnología en Reproducción Animal, Facultad de Ciencias Veterinarias, UBA, Buenos Aires, ARGENTINA

- Erick Platiní Ferreira de Souto, PhD, Professor of Animal Science and Health, Unidade Acadêmica de Medicina Veterinária / CPCE / UFPI, PORTUGAL
- Erick Platiní, PhD, Pathology, Ornithology, parasitology, epidemiology, histopathology, infectious diseases, immunohistochemistry and molecular diagnosis, Universidade Federal de Campina Grande, BRAZIL

Faezeh Modarresi-Ghazani, Drug Applied Research Center, Tabriz University of Medical Sciences, Tabriz, IRAN

Gamil Sayed Gamil Zeedan, PhD, Professor of Microbiology and Virologyat, National Research Center Ministry of High Education, Cairo, EGYPT

H.M. Suranji Wijekoon, Senior Lecturer in Veterinary Teaching Hospital, Faculty of Veterinary Medicine and Animal Science, University of Peradeniya, SRI LANKA; PhD of Veterinary Surgery-Orthopedic and Osteoimmunology, University of Hokkaido, JAPAN

Hadi Haghbin Nazarpak, PhD. Poultry Diseases, Department of clinical sciences, Faculty of Veterinary Medicine, Garmsar Branch, Islamic Azad University, Garmsar, IRAN

Hamed Adel Hamed, PhD, Professor of Microbiology (bacteriology- immunology), Anaerobic bacteria department in VSVRI, EGYPT

Kaaboub El Aid; DVM, Veterinary reproduction, Medea University, ALGERIA

Kálmán IMRE, DVM, PhD, Dr. Habil Vice-Dean, Faculty of Veterinary Medicine Timişoara, Department of Animal Production and Veterinary Public Health, Banat University of Agricultural Sciences and Veterinary Medicine "King Michael I of Romania" from Timisoara, Calea Aradului no. 119, 300645 Timisoara, ROMANIA

- Kholik Lik, DVM, Veterinary, Zoonotic diseases, Epidemiology, Antimicrobial Resistance, WildlifeFaculty of Veterinary Medicine, Universitas Pendidikan Mandalika, INDONESIA
- Konstantinos Koutoulis, DVM, PhD; Avian Pathology; Faculty of Veterinary Science, University of Thessaly, Terma Trikalon, Karditsa, GREECE
- Kuastros Mekonnen Belaynehe, Seoul National University, South Korea/ National Animal Health diagnostics and Investigation Center, ETHIOPIA

Luís Manuel Madeira de Carvalho, Professor Associado com Agregação/Presidente do Conselho Pedagógico, PARASITOLOGIA E DOENÇAS PARASITÁRIAS / DEPARTAMENTO DE SANIDADE ANIMAL, PORTUGAL

Mahdi Alyari Gavaher, DVM, DVSc, Faculty of Veterinary Medicine, Karaj Branch, Islamic Azad University, Karaj, IRAN

- Maryam Karimi Dehkordi, PhD, Veterinary Clinical Pathology, Department of clinical Sciences, Faculty of Veterinary Medicine, Shahrekord Branch, Islamic Azad University, Shahrekord, IRAN
- Misael Chinchilla-Carmona, PhD, Parasitology, Department basic research, Universidad de Ciencias Médicas (UCIMED), San José, COSTA RICA
- Mohamed Shakal, Professor & Head of Poultry Diseases Department, Faculty of Veterinary Medicine, Cairo University, EGYPT; Director of the Endemic and Emerging Poultry Diseases Research Center, Cairo University, Shek Zaed Branch, EGYPT

Mohammed Muayad Taha, Associate Prof., PhD of Animal physiology, University Pendidikan Sultan Idris, MALAYSIA

- Muhammad Abdullahi Mahmud, DVM, MSc, Senior lecturer, Department of Animal Health & Production Technology, Niger State College of Agriculture, NIGERIA
- Muhammad Moin Ansari, BVSc & AH, MVSc, PhD (IVRI), NET (ICAR), Dip.MLT, CertAW, LMIVA, LMISVS, LMISVM, MHM, Sher-e-Kashmir University of Agricultural Sciences and Technology, Faculty of Veterinary Sciences and Animal Husbandry, Division of Veterinary Surgery and Radiology, Jammu & Kashmir, INDIA
- Muhammad Saeed, PhD, Animal Nutrition and Feed Science, College of Animal Sciences and Feed technology, Northwest A&F University, Yangling, 712100, CHINA
- Mulyoto Pangestu, PhD, Lecturer and Laboratory Manager Education Program in Reproduction and Development (EPRD) Dept. Obstetrics and Gynaecology, Monash Clinical School Monash University, Monash Medical, Australia
- Nunna Veera Venkata Hari Krishna, PhD, Assistant Prof., Dept. of Veterinary Surgery & Radiology NTR College of Veterinary Science, Gannavaram, INDIA
- Oluwaremilekun G. Ajakaye, Department of Animal and Environmental Biology, Adekunle Ajasin University, Akungba Akoko, Ondo State, NIGERIA

Ouchetati Imane, DVM, Veterinary reproduction, Skikda University, ALGERIA

- Raafat M Shaapan, Department of Zoonosis, National Research Center, Post Box 12622, El-Tahrir Street, Dokki, Giza, EGYPT
- Rafael Ruiz de Gopegui, DVM, PhD, Professor of Veterinary Internal Medicine, Department of Animal Medicine and Surgery. Veterinary Faculty, Universitat Autónoma de Barcelona, SPAIN
- Rafiqul Islam, Animal Scientist, Krishi Vigyan Kendra, Dhubri, Assam Agricultural University, Bilasipara, PO: Bilasipara, District: Dhubri, State: Assam, INDIA
- RAJ PAL Diwakar, Assistant Professor, Department of Veterinary Microbiology, College of Veterinary Science and A. H., Acharya Narendra Deva University of Agriculture and Technology, Kumarganj. Ayodhya (UP)-224229, INDIA

Robert Mikuła, PhD, Department of Animal Nutrition, Poznan University of Life Sciences, POLAND

Rodrigo Morchón García, PhD, Health, Veterinary Science, Parasitology, Group of Dirofilariosis, Faculty of Pharmacy, Institute of Biomedical Research of Salamanca, University of Salamanca, Salamanca, SPAIN

Roula Shaaban Ibrahim Hassan, Dr., President of Emirates Veterinary Association, UAE

Saghar Karimi, DVM, Resident of Veterinary Radiology, Department of Clinical Sciences, Faculty of Veterinary Medicine, Tehran University, IRAN

Shahrzad Farahbodfard, DVM, School of Veterinary Medicine, Ferdowsi University of Mashhad, Mashhad, IRAN

- Sharun Khan, BVSc. & AH, MVSc. (ICAR-IVRI), NET (UGC), NET (CSIR), Division of Surgery, radiology, small animal. Infectious Diseases, Veterinary Internal Medicine, Veterinary Anatomy, ICAR-Indian Veterinary Research Institute Izatnagar, Bareilly, Uttar Pradesh, INDIA
- Sheikh Adil Hamid, Assistant Professor Dr. (Poultry Science), Division of Livestock Production & amp; Management, FVSc & amp; AH, Shere-Kashmir University of Agricultural Sciences and Technology of Kashmir (J& amp;K), INDIA

Sheila Rezler Wosiacki, PhD, Animal Science, Rua Ourinhos, 2934, Umuarama, Paraná, BRAZIL

- Sherif Mohamed Shawky Mohamed, PhD, Associate Professor of Physiology, Faculty of Veterinary Medicine, University of Sadat City, EGYPT
- Shewangzaw Addisu Mekuria, BSc, MSc, Instructor, department of Animal Production and Extension, University of Gondar, P. O. Box 196, Gondar, ETHIOPIA

Sina Vahdatpour, DVM-DVMS, Faculty of Veterinary medicine, Tabriz Branch, Islamic Azad University, Tabriz, IRAN

- Thakur Krishna Shankar Rao, PhD, Assistant prof, Vanabandhu College of Veterinary Science & Animal Husbandry, Navsari Agricultural University, Navsari Gujarat, INDIA
- Virendra Kumar, PhD, Animal Genetics and Breeding, National Dairy Research Institute, Karnal, Haryana, INDIA
- Wafaa Abd El-Ghany Abd El-Ghany, PhD, Assistant Prof. of Poultry and Rabbit Diseases; Poultry and Rabbit Diseases Department, Faculty of Veterinary Medicine, Cairo University, Giza, EGYPT
- Wesley Lyeverton Correia Ribeiro, MSc, DVM, Animal Health, Veterinary Parasitology, and Public Health, Animal welfare; College of Veterinary Medicine, State University of Ceará, Av. Paranjana, 1700, Fortaleza, BRAZIL
- Yos Adi Prakoso, DVM, MSc, Biopathology, Pharmacology, Faculty of Veterinary Medicine University of Wijaya Kusuma Surabaya, INDONESIA
- Zohreh Yousefi, PhD of Biology, Atatürk University, Erzurum, IRAN

### Advisory Board

Amr Amer, PhD, Professor of Milk Hygiene, Food Control Department, Faculty of Veterinary Medicine, Alexandria University Edfina, Rosetta line, El-Behera, EGYPT

Kai Huang, MD, PhD, Postdoctoral Fellow, Baker Institute for Animal Health, College of Veterinary Medicine, Cornell University, Ithaca, New York, USA

Mahendra Pal, PhD. Ex-Professor of Veterinary Public Health, College of Veterinary Medicine, Addis Ababa University, ETHIOPIA

Alfonso J. Rodriguez-Morales, Hon.D.Sc., Tropical Medicine, Senior Researcher, Faculty of Medicine, Fundacion Universitaria Autonoma de las Americas, Pereira, Risaralda, COLOMBIA

# Volume 13 (2); June 25, 2023

#### Review

### Newcastle Disease Virus in Poultry: Current Status and Control Prospects

Moustapha A, Talaki E, Akourki A, and Ousseini M.

World Vet. J. 13(2): 240-249, 2023; pii:S232245682300026-13

DOI: https://dx.doi.org/10.54203/scil.2023.wvi26

ABSTRACT: Since its first appearance in Java Island, Indonesia, in 1926, Newcastle disease has significantly impacted the global poultry industry, leading to substantial economic losses. The disease has rapidly spread worldwide, becoming endemic comprehensive review of the recent literature on the Newcastle disease virus to contribute to understanding the virus and its virus are classified under a single serotype; however, they are grouped into classes and have been found to have emerging genetic diversity. Although various molecular diagnostic protocols have been developed, many have limitations. Nucleotide variability in the F gene of the Newcastle disease virus seems to explain the false-negative results provided by different real-time reverse transcription polymerase chain reaction protocols. Vaccination combined with biosecurity measures has been shown to limit the devastating effect of the Newcastle disease is being scrutinized, raising questions about their effectiveness over time. The development of reverse genetics offers promising prospects for exploring new generations of attenuated vaccines capable of protecting poultry against clinical diseases and infections, such as Newcastle disease. Keywords: Diagnosis, Genotype, Newcastle disease, Pathogenicity, Poultry, Vaccination Keywords: Diagnosis, Genotype, Newcastle disease, Pathogenicity, Poultry, Vaccination

[Full text-PDF] [Crossref Metadata] [Scopus] [Export from ePrints]

### <u>Review</u>

#### Management Updates on Prepartal Stress Effects on Transition Cow and Calf Health

Nikkhah A, and Alimirzaei M.

World Vet. J. 13(2): 250-257, 2023; pii:S232245682300027-13

DOI: https://dx.doi.org/10.54203/scil.2023.wvj27

ABSTRACT: The transition phase is thought to be the most critical period in high-producing dairy cows' productive cycle. Maternal stresses during the peripartum period affect both dam and newborn calf health. The objective of this review article was to describe the role of prepartal metabolic and environmental stressors on postpartum-related disorders in both cows and newborn calf health. The objective of this review article If the barrier of the peripartum period affect both dam and newborn calf health. The objective of this review article barrier of the peripartum period affect both dam and newborn calf health. The objective of this review article mewborn calf health. The objective of the peripartum period the most critical period in dairy cattle If the barrier of the peripartum period the most critical period in dairy cattle If the barrier of the peripartum period the most critical period in dairy cattle If the barrier of the peripartum period the most critical period to the peripartum period to the transition period between the peripartum period to the peripartum period to the peripartum period. The peripartum period data period the peripartum period. The peripartum period of the peripartum period the peripartum period the peripartum period to the peripartum period the peripartum period. The peripartum period for the peripartum period the peripartum period. The of a transition period data period data period has been frequently investigated. However, the role of stressors such as puritional deficiencies. Heat the peripartum period the peripartum perio on cow health and productivity in the early or overall lactation period has been frequently investigated. However, the role of stressors such as nutritional deficiencies, heat stress, stocking density, and grouping in the late gestation period on the health and performance of cows and calves are much less addressed. Therefore, the present review delineates and reviews updates on the role of maternal stresses during the peripartum period on dam as well as newborn calf physiology and behavior. **Keywords:** Immunity, Management, Metabolic disease, Prepartal stress, Transition cow

[Full text-PDF] [Crossref Metadata] [Scopus] [Export from ePrints]

#### Research Paper

Effectiveness of Solenostemma Argel Extract on Dermanyssus Gallinae in Budgies (Melopsittacus undulatus)

Benmaarouf DK, Laieb A, China B, Khouchane N, and Ben-Mahdi MH.

World Vet. J. 13(2): 258-263, 2023; pii:S232245682300028-13

DOI: https://dx.doi.org/10.54203/scil.2023.wvj28

ABSTRACT: Dermanyssus gallinae (D. gallinae) is an important ectoparasite in veterinary and human medicine due to its role as a vector of infectious disease-causing pathogens and its economic impact. The present study reported the infestation of 45 budgies (Melopsittacus undulatus) reared in an aviary at the Jardin d'essai Zoo, Algiers, Algeria, showing signs of pruntus with sores due to itching. Skin samples were taken from the 45 budgies (26 females, 19 males), 26 nests, and an aviary containing the budgies were microscopically analyzed. The findings indicated the presence of D. gallinae (hematophagous mite) in all budgies and nests. To fight against this red mite, a treatment based on the Solenostemma argel (S. argel) aqueous extract of S. argel aqueous extract 2% showed a fast and effective influence on D. gallinae mites present in the budgies, nests, and aviary. The aqueous extract of S. argel aqueous could be a good candidate in the fight against red mites. Keywords: Aqueous extract, Budgie, Dermanyssus gallinae, Solenostemma Argel

[Full text-PDF] [Crossref Metadata] [Scopus] [Export from ePrints]

#### Research Paper

The Protective Effects of Melatonin against Brain Disorders Induced by the Western Diet in Male Rats

Ravshan AR, Abdulwahid AA, and Alsaedi AA.

World Vet. J. 13(2): 264-284, 2023; pii:S232245682300029-13

DOI: https://dx.doi.org/10.54203/scil.2023.wvj29

ABSTRACT: Globally, the effects of consuming a diet rich in fat have gained great concerted attention. The current study was of 30 adult male white local Iragi rats were randomly assigned to three equal groups, including control (CC), high-fat diet (HPD), and melatonin group (HPD+M, a high-fat diet along with intrapertoneal injections of 10 mg/kg body weight melatonin) for 8 weeks. The rats were analyzed in terms of brain tissue concentration of dopamine concentration of the HPD group after 8 weeks of treatment, compared to CC and HPD+M groups. Moreover, there was a significant increase in brain TNF-co concentration in the group Fd HPD, compared with CC and HFD-H. Finally, the melatonin revue system impairments and anxiety induced by HPD in rats. After 8 weeks, the histological examination revealed that brain section rats on an HFD inflammatory cells in the meninges. The HFD-HM groups showed normal meninges without any inflammatory cudate except for a fave congestions in the biod vessels with marked cerebral edema, where there was a dilation of Virchow-Robin space, severe congestion, and infiltration of or mild vacuolations in the cerebral tissue, gliosis, and astrocytosis. In contrast, male rats fed an HFD showed vacudate in the and exceptagia in brain tissue and a marked aggregation of the proliferation of astrocytes and a proliferation of mercylais called in the cerebral. In conclusion, HFD impairs brain neurotransmitters, induces pro-inflammatory cudate sexcel for a fave congestions in the biod vessels and a proliferation of astrocytes and a proliferation of mercylais ad astrocytosis. In contrast, male rats fed an HFD showed vacudate mercycen for a fave congestions in the biod wessels and a proliferation of mercylais and proliferation of mercylais except for a fave conducters in the advergence of the creditation of mercylais except and a proliferation of mercylais except for a fave conducters in the doop mercylais except for a fave congestions in the biod weessels and a proliferation of mercylais exc

[Full text-PDF] [Crossref Metadata] [Scopus] [Export from ePrints]

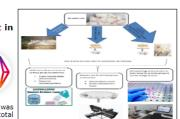

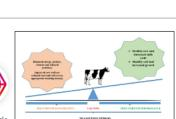



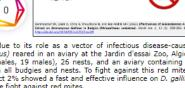

W WO W

\*\*

0

#### Research Paper

Treatment Effects of Chitosan Nanoencapsulated Bromelain against Gastrointestinal Nematodes and Coccidia in Goats of Kenva

Daiba AR, Kagira JM, Ngotho M, Kimotho J, and Maina N.

World Vet. J. 13(2): 285-292, 2023; pii:S232245682300030-13

DOI: https://dx.doi.org/10.54203/scil.2023.wvi30



0

ABSTRACT: The management of gastrointestinal nematodes (GIN) and coccidiosis of livestock relies on the use of commercial and the minic; however, the excessive and frequent usage of these drugs has led to the substantial and dramatic development of anthelminit; now a server, the excessive and frequent usage of these drugs has led to the substantial and dramatic development of anthelminit; now a server, the excessive and frequent usage of these drugs has led to the substantial and dramatic development of anthelminit; now a server, the excessive and frequent usage of these drugs has led to the substantial and dramatic development of GIN and coccidia in goats. Additionally, the study assessed the safety of CNB in the goats. Bromelain was extracted from the pineapple peels and then encapsulated using chitosan. A total of 20 healthy male goats naturally infected with GIN and coccidia were used. The goats were separated into four treatment groups, with five goats per each. The CNB was orally administered at dosages of 270 and 90 mg/Kg, once daily for 60 days. Fecal egg counts (FEC), fecal oocyst counts (FOC), packed Albendazole were 73.41% and 79.54% at day 7 post-treatment. Also, the reduction of FEC and FOC was 100%) at 28 days of treatment in goats treated with 270 mg/Kg CNB. and the group that received 270 mg/Kg CNB at day 7 (84.12%) did not show a significant difference with Diclazuril (82.12%). The FEC and FOC were zero (reduction of FEC and FOC was 100%) at 28 days of treatment in goats treated with 270 mg/Kg CNB. Duting the monitoring period, no mortalities and no clinical signs were observed in the treated goats. The PCV, AST, ALT, creatinne, and urea levels for the goats in all groups were within normal limits. No pathological lesions were observed in the goats organs. In collusion, the results demonstrated that repeated (60 days) dosages of 270 mg/Kg CNB. Duting the development of a novel product for managing helminitiasi and occidial efficacy. Bromelain, Chitosan, Encapsulation, Goat Keywords: Anthelmintic, Anticoccidial efficacy, Bromelain, Chitosan, Encapsulation, Goat

[Full text-PDF] [Crossref Metadata] [Scopus] [Export from ePrints]

#### Research Paper

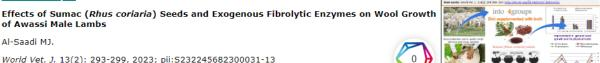

World Vet. J. 13(2): 293-299, 2023; pii:S232245682300031-13

DOI: https://dx.doi.org/10.54203/scil.2023.wvj31

ABSTRACT: Nutrition can have a significant effect on animal production. In recent years, many compounds have been widely used as feed additives to stimulate animals' appetites and consequently improve animal productivity. Exogenous fibrinolytic enzymes are one of these feed additives, which have been used as a digestive stimulant in different types of animals. Sumac (*Rhus coriaria*) seeds and leaves have been widely used as an appetite stimulant. Therefore, this study aimed to determine the dietary effects of using 0.3% exogenous fibrolytic enzymes and 3% of grinds *Rhus coriaria* seeds on wool production and some physical traits of the Awassi lambs. Twenty-four male Awassi lambs with an average age of 4 months were randomly assigned to four dietary treatments, each containing six animals. The control group received a basal diet equivalent to 2% of body weight. The second group received the same diet supplemented with 3% sumac (*Rhus coriaria*) powder. The third group received the basal diet supplemented with 0.3% exogenous fibrolytic enzymes (protease, amylase, and cellulase). The fourth group received the basal diet supplemented with both 3% *Rhus Coriaria* powder and 0.3% exogenous fibrolytic enzymes (protease, amylase, and cellulase). The fourth group received the basal diet supplemented with both 3% *Rhus Coriaria* powder and 0.3% exogenous fibrolytic enzymes (protease, amylase, and cellulase). The fourth group received the basal diet supplemented with both 3% *Rhus Coriaria* powder and 0.3% exogenous fibrolytic enzymes (protease, amylase, and cellulase). The fourth group received the basal diet supplemented with both 3% *Rhus Coriaria* powder and 0.3% exogenous fibrolytic enzymes the experiment lasted 130 days in the animal house belonging to the College of Veterninary Medicine in Iraq. Some wool traits, including wool staple length, clean wool weight, greasy wool weight, wool fiber length, and wool fiber diameter, were measured. The results revealed significant differences in all measured wool quality t ABSTRACT: Nutrition can have a significant effect on animal production. In recent years, many compounds have been widely

Keywords: Awassi Lambs, Fibrolytic enzymes, Staple, Rhus Coriaria, Wool

[Full text-PDF] [Crossref Metadata] [Scopus] [Export from ePrints]

#### Research Paper

Semen Cryopreservation Quality and Sperm Kinematics of Saanen Goats Using Different Diluents

Nisfimawardah L, Firmawati A, Ihsan MN, Susilawati T, and Wahjuningsih S.

World Vet. J. 13(2): 300-309, 2023; pii:S232245682300032-13

DOI: https://dx.doi.org/10.54203/scil.2023.wvj32

0

ABSTRACT: The success of artificial insemination (AI) in small ruminants, especially goats, depends on the quality of frozen semen. Therefore, the current study aimed to determine the quality of various diluents, including tris-egg yolk, AndroMed®, and OviXcell®, on semen quality. The fresh semen samples from three male Saanen goats aged 1.5-2 years were collected and the mean individual motility of samples was recorded at 70%. The cryopreservation quality of the semen was evaluated based on motility, viability, abnormality, and total sperm motility (TSM) indexes. The present laboratory experiment was performed with 3 treatments and 10 repetitions. The treatments in this study were T0 (tris-egg yolk), T1 (AndroMed®), and T2 (OviXcell®). The results showed no significant difference in all treatments quarks. However, there were no significant differences among the three groups in terms of motility, progressiveness, distance curved line, distance straight line, average velocity straight line, straightness, amplitude lateral head, beat cross frequency, and woble kinematic parameters. Motility was higher in T1 than in T0 and T2. In conclusion, the use of various diluents, such as tris-egg yolk, AndroMed®, and OviXcell®, can maintain the quality of frozen spermatozoa for over 24 hours, including motility, viability, abnormality, and TSM. Kinematic parameters obtained using CASA IVOS II can provide relevant information for various parameters using these

Keywords: Computerized Assisted Sperm Analyzer, Goat's sperm, Saanen goats, Semen guality, Sperm cryopreservation

[Full text-PDF] [Crossref Metadata] [Scopus] [Export from ePrints]

#### Research Paper

#### Prevalence of Intestinal Protozoa in Pigs of Northern Black Sea Region, Ukraine

Bohach O, Bogach M, Panikar I, Antipov A, and Goncharenko V.

World Vet. J. 13(2): 310-317, 2023; pii:S232245682300033-13

DOI: https://dx.doi.org/10.54203/scil.2023.wvj33

ABSTRACT: Intestinal protozoan parasites threaten the health and welfare of pigs and impair the sustainability of pig farms, resulting in monetary losses. The present study aimed to determine the distribution of protozoa in large white pigs in the farms of Odesa, Mykolaiv, and Kherson regions in Ukraine. The parasitological surveys were conducted from March 2020 to three types of farms, including four large farms (> 100 sows), six medium farms (25-100 sows), and eight surveys were conducted from March 2020 to three types of farms, including four large farms (> 100 sows), six medium farms (25-100 sows), and eight surveys were conducted from March 2020 to three types of farms (> 100 sows), six medium farms (25-100 sows), and eight surveys were conducted from March 2020 to the types of farms (> 100 sows), six medium farms (25-100 sows), and eight surveys were conducted from March 2020 to the types of farms (> 100 sows), six medium farms (25-100 sows), and eight surveys were conducted from March 2020 to the types of farms, including four large farms (> 100 sows), six medium-sized, and small farms, (see types of farms), including indicated that Isospores were determined using McMaster's method in Raynaud's modification, cryptosporidiu by staining medium-sized, and small farms, tepsectively). The findings indicated that Isospore suis and Eimeria spp. were most commonly present in piglets aged 0-2 months in large (29.7% and 23.0%, respectively), medium (32.3%, 29.4%), and small farms (30.0%, 13.5%). Balantidium coli was not registered in pigs from large farms, and in piglets 2-4 months and targe farms (16.2%, 7.1%). In large and medium-sized farms of the Northern Black Sea region, mono infestations were recorded the most (73.6%, 72.0%), while mixed two-comount infestation dominated (52.5%) small farms. Intestinal protozoa should be considered in the differential diagnosis of intestinal disorders as major factors or .concomitant intestinal pathogens

[Full text-PDF] [Crossref Metadata] [Scopus] [Export from ePrints]





#### Research Paper

#### Phylogenetic Analysis and Detection of Drug Resistance Gene in Theileria annulata Isolated from Buffaloes

Fadel ShR, Abed HH, and Alhaboubi AR.

World Vet. J. 13(2): 318-323, 2023; pii:S232245682300034-13

DOI: https://dx.doi.org/10.54203/scil.2023.wvj34



0

ABSTRACT: Bovine theileriosis, caused by Theileria annulate, is disease affecting cattle and buffaloes worldwide. The current study aimed to screen the blood samples of 30 naturally suspected local buffaloes infected with Theileria species. The blood samples were initially examined by light microscopic and then the positive samples were subjected to PCR reactions. All 30 animals indicated clinical symptoms, such as high fever, loss of appetite, the presence of the hard tick, and enlargement of lymph nodes. The amplified products of 185 rRNA avere analyzed, along with molecular detection of the drug-binding site alterations and interrelated changes in the cytochrome b (cyto b) gene. Blood smears revealed the presence of infected erythrocytes with Theileria spectra DNA amplified with partial 185 rRNA and cyto b genes. The sequencing data were obtained from GeneBank using the accessing the avere obtained from GeneBank using the accessing differences were observed between the Iraqi isolate 0M937770.1 and strains from India, Iran, and Turkey. The data obtained from the current study may reveal the genetic alteration of the local strain in the drug-target codons, which are found in one isolate and are different from the GenBank isolates. The results suggest that the failure of buparvaquone therapy might be due to the resistance to cyto b gene. Keywords: Buffalo, Buparvaquone, Gene, Theileria annulata Keywords: Buffalo, Buparvaquone, Gene, Theileria annulata

[Full text-PDF] [Crossref Metadata] [Scopus] [Export from ePrints]

#### Research Paper

Protective Role of Rosa damascena Miller hydroalcoholic extract on Oxidative Stress Parameters and Testis Tissue in Rats Treated with Sodium Arsenite

AKhorasgani EM, and Mahdian Sh.

World Vet. J. 13(2): 324-331, 2023; pii:S232245682300035-13

DOI: https://dx.doi.org/10.54203/scil.2023.wvj35

ABSTRACT: Regarding the strong antioxidant properties of Rosa damascene extract, this study aimed to investigate the protective role of Rosa damascene Miller hydroalcoholic petal extract on oxidative stress parameters and testis tissue in rats treated with sodium arsenite. To this end, 30 male rats were divided into five groups, including control, positive control (treated with arsenite), and three groups of patients affected by sodium arsenite with 150 mg/kg, 300 mg/kg and 450 mg/kg. Rosa damascene extract for 34 days by gavage. The animals were then anesthetized, and the blood samples were collected from the heart. The left testis was removed for histopathological studies. The findings revealed that Sodium arsenite in the positive group caused a significant reduction in TAC, testosterone, and serum Luteinizing hormone (LH) and a significant increase in serum Malondialdehyde. In addition, there was no statistically significant difference among the groups regarding the amount of Follice stimulating hormone (FSH). Moreover, the consumption of Rosa damascene extract with sodium arsenite acused a significant increase in testosterone, LH, and FSH compared to the positive control group. Histopathological results showed that in the experimental group receiving a dosage of 300 mg/kg b.w and the control group, the number of sperm tubes increased, and the germinal epithelium's thickness was appropriate. Daily treatment with Rosa damascene extract with a dosage of 300 mg/kg b.w for 34 days could improve the changes caused by sodium arsenite and reduce Malondialdehyde levels. Thus, it seems that Rosa damascene hydroalcoholic extract can effectively improve the male reproductive system's function. male reproductive system's function. rds: Oxidative stress, Rats, Rose petals, Sodium arsenite, Testis

[Full text-PDF] [Crossref Metadata] [Scopus] [Export from ePrints]

#### Research Paper

Protection of Khaki Campbell Ducks against Duck Plague Using an Inactivated Duck Plague Vaccine

Ahamed T, Sultana P, Rahman MZ, Bose P, Islam MR, Khatun MM, and Islam MA.

World Vet. J. 13(2): 332-340, 2023; pii:S232245682300036-13

DOI: https://dx.doi.org/10.54203/scil.2023.wvj36

ABSTRACT: Duck plague (DP) or duck viral enteritis is a fatal viral disease of ducks that causes huge economic losses in the duck industry. The present study was performed to determine the immune response and protective efficacy of an inactivated DP vaccine prepared from a local virulent DP virus. A virulent DP virus was obtained from the laboratory repository of the Department of Microbiology and Hygiene, Bangladesh Agricultural University, Mymensingh (Bangladesh). The DP virus (EID<sub>50</sub>

Department of Microbiology and Hygiene, Bangladesh Agricultural University, Mymensingh (Bangladesh). The DP virus (EID<sub>50</sub>  $10^{5.3}$ /ml) was inactivated using 0.04% formalin. The alum (40 g/L) was added to the inactivated DP virus as an adjuvant. A total of 60 Khaki Campbell male ducks aged 17 weeks were randomly divided into three groups. Ducks of groups A (n = 20) and B (n = 20) were vaccinated intramuscularly in the breast muscle with 1 ml of inactivated DP vaccine and a live attenuated DP vaccine, respectively. Ducks of groups C (n = 20) were kept as unvaccinated control. Booster vaccination was administered at 2 weeks after primary vaccination. Antibody titers of vaccinated ducks were measured at 7, 14, 21, and 28 days post-vaccination (DPV) using a passive haemagglutination (PHA) test. Ducks of both vaccinated and unvaccinated groups were challenged with 1 ml virulent DP virus (EID<sub>50</sub> 10<sup>4.3</sup>/ml) at 28 DPV. Clinical signs, morbidity and mortality, and gross pathological lesions of vaccinated ducks of group A at 7, 14, 21, and 28 DPV were 5 ± 0.43, 26 ± 1.71, 43 ± 3.28, respectively. Ducks in group B had mean serum PHA antibody titers of 21 ± 1.71, 41 ± 3.28, 52 ± 3.41, and 84 ± 7.25 at 7, 14, 21, and 28 DPV, respectively. No mortality or gross pathological lesions were observed in vaccinated ducks affer they were subjected to a challenge infection. Additionally, no significant difference was observed between groups A and B in terms of the challenge infection. The mortality rate of the control group of ducks was 70%. Hemorrhage in the trachea and intestine and necrotic foci in the liver were seen in unvaccinated DP vaccine to ducks of proup of ducks was 70%. Hemorrhage in the trachea and intestine and necrotic foci in the liver were seen in unvaccinated control ducks (group C). Experimentally developed inactivated DP vaccine induced a protective serum antibody titer and conferred 100% protection against virulent challenge infection up to 10 days observation period. up to 10 days observation period. Keywords: Duck plague, Khaki Campbell, Protective efficacy

[Full text-PDF] [Crossref Metadata] [Scopus] [Export from ePrints]

#### **Research** Paper

Effects of Commercial and Homemade Extenders on Post-thaw Sperm Quality and Fertility of Semen from Ethiopian Indigenous Horro Chicken Breed

Getachew T, Goshu G, and Lemma A.

World Vet. J. 13(2): 341-347, 2023; pii:S232245682300037-13

DOI: https://dx.doi.org/10.54203/scil.2023.wvj37

ABSTRACT: Cryopreservation of spermatozoa represents an important strategy for *in vitro* programs designed for the conservation of the genetic material of livestock populations. The objective of this study was to evaluate the effects of homemade tris-egg yolk-based and commercial poultry semen extenders on post-thaw sperm quality, fertility, and hatchability of semen from the Ethiopian Indigenous Horro chicken breed. A total of 30 roosters were used for semen collection, and 160 adult hens were inseminated artificially. The collected, qualified, and pooled semen samples were divided into three groups. Each semen sample were divided into three groups. Each semen sample was diluted with a homemade tris-egg yolk-based extender, Dimethyl-formamide commercial extender, and Commercial Bettsville Poultry Extender. Each extended semen was further divided into 20 sterile tubes as replicates. The extended semen samples were cryopreserved in liquid nitrogen using standard procedures. Changes in post-thaw spermatozoa mass and progressive motility, *in vitro* viability, morphological abnormality, fertility, and hatchability between commercial and homemade cryoprotectants. However, no significant differences in progressive sperm motility, motility, and *in vitro* viability between commercial and homemade cryoprotectants. However, no significant difference was observed in mass motility across the extender set. The commercial Dimetrical Dimetrical Dimetrical Dimetrical Distributive between the control treatment and commercial extenders in terms of fertility and hatchability rate. However, there was a significant difference between the control treatment and commercial extenders in terms of fertility and hatchability rate. However, there was a significant difference between the control treatment and commercial extenders in terms of fertility and hatchability are recommended to enhance the fertility and hatchability of the semen. Keywords: Cryopreservation, Horro, *In vitro* viability, Morphology, Motility, Semen, Sperm

[Full text-PDF] [Crossref Metadata] [Scopus] [Export from ePrints]





0

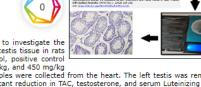

#### Research Paper

Pathologic-anatomical Changes in the Comorbidity of Eimeriosis and Tuberculosis in Domestic Chicken and Decorative Pheasants (Phasianus colchicus L., 1758)

Liulin P, Bogach M, Lyakhovich L, and Ulyanizka A.

World Vet. J. 13(2): 348-359, 2023; pii:S232245682300038-13

DOI: https://dx.doi.org/10.54203/scil.2023.wvj38

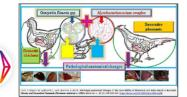

ABSTRACT: The study of patho-anatomical changes is essential in identifying pathological processes and diagnosing especially comorbid pathologies. The aim of this study was to reveal pathological changes and differences in the spontaneous comorbidity of tuberculosis (*Mycobacterium avium*) and eimeriosis (*Eimeria* spp.) in adult chickens and ornamental pheasants. The paper highlighted the results of pathological-anatomical changes in adult domestic chickens (n = 17) and ornamental pheasants (n = 5) with spontaneous comorbidity of eimeriosis and tuberculosis. Mycobacteria was detected using bacterioscopy of smears-prints from fragments of organs and *Eimeria* occysts were detected by the Füllenborn flotation method. In pheasants, tubercular granulomas were found in the intestine, liver, and spleen in combination with scarring and swelling of the wall and mesentery, and venous stasis in the mesenteric vessels. In addition, hematomas and organ destruction in the liver and inflammation, edema, hyperplasia, and small hemorrhages in the area of the cecal-intestinal diverticuluun. Tuberculous nodules, internal hemorrhages around the perimeter of the tubercle, and devascularization were observed in the spleen. The present study revealed notable differences in the pathological and anatomical changes resulting from the comorbidity of eimeriosis and tuberculosis, Comorbidity, Eimeriosis, Intestine, Liver, Pathological change, Spleen

[Full text-PDF] [Crossref Metadata] [Scopus] [Export from ePrints]

#### Research Paper

Effects of Hydroxychloroquine and Tacrolimus on Discoid Facial Lupus Erythematosus in a Dog

Zhelavskyi M, Kernychnyi S, and Betlinska T.

World Vet. J. 13(2): 360-364, 2023; pii:S232245682300039-13

DOI: https://dx.doi.org/10.54203/scil.2023.wvj39

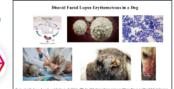

ABSTRACT: Discoid lupus erythematosus is lupus in dogs an autoimmune disease that affects the skin. A 6-year-old, 38 kg, male German Shepherd dog was taken to the Small Animal Hospital at the University in Kyiv, Ukraine with a history of progressive skin lesions. The indications of discoid lupus erythematosus in dogs manifested as red, scaly macules or papules on the skin's surface. These gradually develop into follicular plugging, disc-shaped plaques with adherent scales, and peripheral hypergimentation. The oral hydroxychloroquine was used for medication and the prescribed dosage was 5.0 mg per kilogram of the dog's weight, administered once daily. The hydroxychloroquine was gradually reduced and discontinued within a month. Concomitant with the hydroxychloroquine treatment, the application of tarcolimus cream (Protopic<sup>®</sup> 0.03%) was initiated. The veterinary physician also advised the dog owner to limit sun exposure to avoid any adverse effects. After a four-week period, there was a decrease in pruritus and erythema, and plaques had flattened although the skin still had some pactryhy hypergimentation. The use of deproteinized calf blood extract gel (Scalesca<sup>(R)</sup>) of the result of the two relevant data the scale leave to the initian enverted that the dog near to favor used flattened. The use of the proteinized calf blood extract gel (Solcoseril<sup>®</sup> Gel for external 4.15 mg/1 g, Legacy led to the complete disappearance of the initial redness and prevented the appearance of new skin lesions. These results can be considered as a safe and effective alternative to conventional treatment methods. Keywords: Dog, Discoid lupus erythematosus, Treatment

[Full text-PDF] [Crossref Metadata] [Scopus] [Export from ePrints]



pii: S232245682300039-13 Received: 05 April 2022 Accepted: 21 May 2023

CASE REPORT

# Effects of Hydroxychloroquine and Tacrolimus on Discoid Facial Lupus Erythematosus in a Dog

Mykola Zhelavskyi <sup>1</sup>, Serhii Kernychnyi <sup>2</sup>, Tamara Betlinska <sup>2</sup>

<sup>1</sup>Vinnytsia National Agrarian University, Sonyachna Str., 3, Vinnytsia, 21008, Ukraine

<sup>2</sup>Higher educational institution Podillia State University, Shevchenko Str., 12, Kamyanets-Podilsky, 32302, Ukraine

\*Corresponding author's Email: nicoladoctor@gmail.com

### ABSTRACT

Discoid lupus erythematosus is an autoimmune disease that affects the skin in dogs. 6-year-old male German Shepherd weighing 38 kg was taken to the Small Animal Hospital at the University in Kyiv, Ukraine, with a history of progressive skin lesions. The indications of discoid lupus erythematosus in dogs manifested as red, scaly macules or papules on the skin's surface. These gradually develop into follicular plugging, disc-shaped plaques with adherent scales, and peripheral hyperpigmentation. The oral hydroxychloroquine was used for medication, and the prescribed dosage was 5.0 mg per kilogram of the dog's weight, administered once daily. The hydroxychloroquine was gradually reduced and discontinued within a month. Concurrent with the hydroxychloroquine treatment, the application of tacrolimus cream (Protopic<sup>®</sup> 0.03%) was initiated. The veterinary physician also advised the dog owner to limit sun exposure to avoid any adverse effects. After a four-week period, there was a decrease in pruritus and erythema, and plaques had flattened although the skin still had some patchy hyperpigmentation. Approximately 3-4 weeks later, the veterinarian determined that the dog had achieved clinical remission as all the skin lesions had become completely flattened. The use of deproteinized calf blood extract gel (Solcoseril<sup>®</sup> Gel for external 4.15 mg/1 g, Legacy led to the complete disappearance of the initial redness and prevented the appearance of new skin lesions. These results can be considered as a safe and effective alternative to conventional treatment methods.

Keywords: Dog, Discoid lupus erythematosus, Treatment

# INTRODUCTION

The first description of the clinical manifestation of hitherto unknown skin disease in a dog that resembled human discoid lupus erythematosus was made in 1979 (Olivry et al., 2018; Marín-García and Llobat, 2022). Later, conflicting data regarding this dermatological pathology were found in the literature, which was reflected in the further improved nosological classification (Kuhn and Landmann, 2014). The first attempts to classify lupus erythematosus were based on the clinical pathology signs, such as systemic bullous type I form, exfoliative, and vesicular form of discoid lupus erythematosus (Salas and Kotschwar, 2014; Lecaros-Cornejo et al., 2015; Fukushima et al., 2021). Pathogenesis of the disease has complex mechanisms of development, which are still thoroughly studied by scientists from different countries of the world (Garelli et al., 2021). The etiology of discoid form lupus is multifactorial and includes environmental exposures, stochastic factors, and genetic susceptibility (Fernandes et al., 2016; Tham et al., 2020). Great progress has been made in understanding the pathogenesis of immune mechanisms (Banovic et al., 2017; Di Cerbo et al., 2021; Amudzi et al., 2022). To understand the mechanisms behind tissue damage and loss of tolerance, investigating lymphocyte signaling, phagocyte function, immune cell apoptosis, and interferon production pathways are crucial areas of study (Zhelavskyi, 2021). A better understanding of the pathogenesis of discoid form lupus has led to renewed interest in targeted therapy, and researchers are now on the cusp of developing targeted immunotherapy (Zhang et al., 2017; Zhelavskyi et al., 2020; Treeful et al., 2022).

Autoimmune reactions lead to the pathogenesis of lupus erythematosus. In a certain way, this creates certain difficulties for doctors in diagnosing and treating animals (Ferrigno et al., 2019; Zhou et al., 2021). The current study presented a novel approach to treating facial discoid lupus erythematosus (FDLE) in a German Shepherd dog, which has not been previously described in the veterinary literature.

# MATERIALS AND METHODS

### **Ethical approval**

The dog belonged to private owners, and written informed consent was obtained from them. Clinical studies were conducted in accordance with the Law of Ukraine "On Protection of Animals from Cruel Treatment" (No. 3447-IV of

February 21, 2006) and the requirements of the European Commission for the treatment of vertebrates and protection against thirst, hunger, malnutrition, discomfort, fear, pain, and suffering.

# **Case presentation**

A 6-year-old male German Shepherd weighing 38 kg was brought to the Small Animal Hospital, Kyiv, Ukraine, due to developing skin lesions that gradually worsened. The research was conducted during May-June 2022. These nasal plaques initially appeared as itchy, scaly, erythematous lesions.

Despite conducting blood tests (morphological and biochemical) and numerous screenings for parasites and dermal mycosis, the underlying cause of the dog's clinical symptoms could not be identified. The dog was given various courses of medication, including corticosteroids (prednisolone at a dose of 4 mg/kg orally once a day) and enrofloxacin (4.0 mg/kg orally once daily), for 14 days, leading to some improvement. The clinical signs (hyperemia faces and pruritus) returned immediately upon discontinuation of therapy.

At the beginning of treatment and the dynamics of therapy, a detailed clinical examination of the patient was carried out. Parasitic diseases and dermatomycoses were not verified during the laboratory examination of slides obtained from the affected areas of the body. Treatment (determination of doses and duration of the course) was carried out on the basis of existing protocols (Gutfreund et al., 2013; Rossi et al., 2015). The originality of the research lies in the combination of drugs and the use of means for tissue regeneration.

The dog was given oral hydroxychloroquine (Plaquenil<sup>®</sup> Sanofi, France) at a dosage of 5.0 mg/kg once a day (Roxane Laboratories), which was gradually reduced and stopped over the course of a month. Concurrently, the dog was also treated with Crème tacrolimus (Protopic<sup>®</sup> 0.03% Crème, LEO Laboratories Limited, Denmark) and was advised to avoid excessive sun exposure (the cream was applied in a thin layer once a day). After four weeks, the dog's itchiness and redness had disappeared, and the plaques had flattened, although some mottled hyperpigmentation remained. Complete remission was estimated to have occurred in the following 3-4 weeks, as all skin lesions had completely flattened. The application gel deproteinized calf blood extract (Solcoseril<sup>®</sup> Gel for external 4.15 mg/1 g, Legacy Pharmaceuticals Switzerland, GmbH) stimulated the disappearance of erythema and tissue repair.

### **Clinical signs**

The initial skin lesions are characterized by redness and scaling, which gradually transform into disc-shaped plaques with attached scales, comedones, and darkening around the edges. These plaques combine, causing central scarring and loss of pigmentation (Ferrigno et al., 2019; Zhou et al., 2021). The initial skin manifestations in dogs involve erythema, loss of pigmentation, and scaling, which can advance to erosions with crust formation if the skin surface is disrupted. The lesions typically affect the nose, and dogs may also develop skin lesions on the upper back (Kuhn and Landmann, 2014; Olivry et al., 2018).

The dorsal nasal region was affected by partial baldness and consolidating annular to polycyclic, hyperpigmented plaques with fine silvery scaling (Figure 1 a). The central part of hyperpigmented lesions started to lose the normal skin texture. On the other hand, early skin lesions in canine FDLE typically involve scaling, depigmentation, and erythema, which then progress to erosions and ulcers that result in atrophy and loss of the nasal planum's structure (Figure 1 b). Crusting can occur when there is damage to epithelial integrity. Moreover, skin lesions can have an effect on the nasal planum. Starting from day 5, there was a gradual decrease in hyperemia of the wound and skin around the wound, itching, and pain reaction. From day 10 of treatment, a gradual epithelization of the wounds took place. Complete tissue regeneration was seen on day 30 (Figure 2).

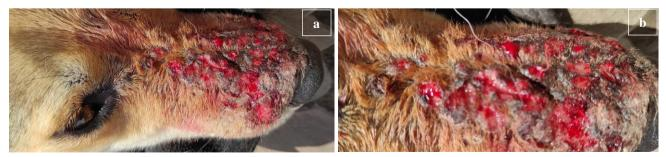

**Figure 1.** Clinical characteristics of canine facial discoid lupus erythematosus in a German Shepherd dog. **a**: Erythematous, depigmented, ulcerated, and crusted nasal lesions of facial; **b**: Complete loss of cobblestone appearance is visible (magnification 2.5)

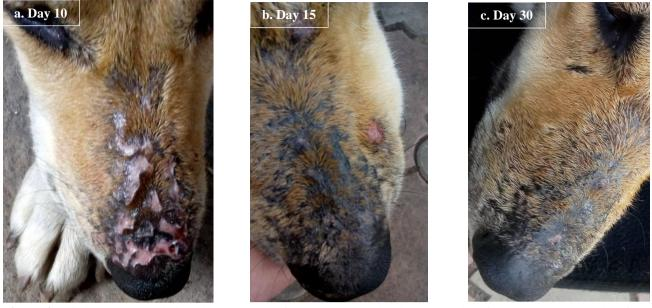

**Figure 2.** Clinical changes during the treatment of a German Shepherd dog; Starting from day 5, hyperemia of the wound and skin around the wound, itching, and pain reaction gradually decreased. **a:** A gradual epithelization from day 10 of treatment, **b:** Wound healing (day 15), **c:** Tissue repair on day 30

# DISCUSSION

Over the past decades, there have been accumulated data on the diagnosis and treatment of canine FDLE in dogs. There are more and more data on immunogenetic factors and the manifestation of autoimmune reactions in this pathology (Chong et al., 2022). Despite this, veterinarians are actively searching for effective methods and means of treatment. For the most part, therapy focuses on the use of drugs that have an immunosuppressive effect. Earlier research has indicated that immunosuppressive doses of corticosteroids are effective in treating patients with discoid lupus erythematosus (Hyun et al., 2021). It has been suggested that the combination of tetracycline and niacinamide, with or without corticosteroids, may be a viable treatment combination (Rossi et al., 2015). In the treatment of discoid lupus erythematosus, cyclosporine (a systemic calcineurin inhibitor) has been administered either as a monotherapy or in combination with glucocorticoids (Banovic et al., 2014). Topical application of tacrolimus has been found to be an effective treatment for autoimmune skin conditions (Gutfreund et al., 2013). The use of tacrolimus in discoid lupus erythematosus of dogs has been reported (Hyun et al., 2021).

The gel form of solcoseryl, a medication derived from protein-free dialysate from calf blood, was applied as a treatment. Solcoseryl increased adhesion, migration, proliferation, and wound healing (Martí-Carvajal et al., 2014).

Open sources provide limited information on the use of solcoseryl in clinical practice. Fragmentary reports are available regarding the treatment of patients with corneal lesions and dermatological problems (Nam and Maen, 2019). The positive dynamics of treatment give prospects for the combined use of drugs (hydroxychloroquine, tacrolimus, and solcoseryl gel) with discoid lupus erythematosus in canis.

In this case, the proposed therapy can be used by clinicians for the therapy of discoid facial lupus erythematosus in dogs. Further research and the development of pharmacology will be an excellent impetus for the development of effective treatments.

# CONCLUSION

The treatment of clinical features of facial discoid lupus erythematosus by hydroxychloroquine, tacrolimus, and gel deproteinized calf blood extract ointment in a German Shepherd dog had successful results. No drug-related side effects were seen. These results can be considered in the treatment of facial discoid lupus erythematosus and suggested to be an alternative to previous standard treatments.

# DECLARATIONS

### Acknowledgments

This article is a part of the classes of the Academy of Sciences, Higher School of Ukraine.

# Funding

The present study had no financial support.

# **Competing interests**

There is no conflict of interest.

# **Ethical consideration**

The authors considered all necessary ethical issues (e.g., plagiarism, consent to publish, misconduct, data fabrication and/or falsification, double publication and/or submission, and redundancy).

# Authors' contributions

Mykola Zhelavskyi conceived of the presented idea. Mykola Zhelavskyi and Serhii Kernychnyi verified medical history, contributed to data, carried out the experiment, wrote a manuscript, and prepared the article for submission. Tamara Betlinska participated in its design and coordination and helped to draft the manuscript. All authors read and approved the final manuscript.

# REFERENCES

- Amudzi AA, Piedra-Mora C, Ma DJ, Wong NB, David CN, Robinson NA, Almela RM, and Richmond JM (2022). Using gene expression analysis to understand complex autoimmune skin disease patients: A series of four canine cutaneous lupus erythematosus cases. Frontiers in Veterinary Science, 9: 778934. DOI: <u>https://www.doi.org/10.3389/fvets.2022.778934</u>
- Banovic F, Olivry T, and Linder KE (2014). Ciclosporin therapy for canine generalized discoid lupus erythematosus refractory to doxycycline and niacinamide. Veterinary Dermatology, 25(5): 483-e79. DOI: <u>https://www.doi.org/10.1111/vde.12139</u>
- Banovic F, Robson D, Linek M, and Olivry T (2017). Therapeutic effectiveness of calcineurin inhibitors in canine vesicular cutaneous lupus erythematosus. Veterinary Dermatology, 28(5): 493-e115. DOI: <u>https://www.doi.org/10.1111/vde.12448</u>
- Chong E, Austel M, and Banovic F (2022). A retrospective evaluation of the steroid-sparing effect of oral modified cyclosporin for treatment of canine pemphigus foliaceus. Veterinary Sciences, 9(4): 153. DOI: <u>https://www.doi.org/10.3390/vetsci9040153</u>
- Di Cerbo A, Giusti S, Mariotti F, Spaterna A, Rossi G, and Magi GE (2021). Increased expression of toll-like receptor 4 in skin of dogs with discoid lupus erythematous (DLE). Animals, 11(4): 1044. DOI: <u>https://www.doi.org/10.3390/ani11041044</u>
- Fernandes M, Rosa N, Esteves E, Correia MJ, Arrais J, Ribeiro P, Vala H, and Barros M (2016). CanisOme--the protein signatures of canis lupus familiaris diseases. Journal of Proteomics, 136: 193-201. DOI: <u>https://www.doi.org/10.1016/j.jprot.2016.01.005</u>
- Ferrigno A, Hoover K, Blubaugh A, Rissi D, and Banovic F (2019). Treatment of exfoliative cutaneous lupus erythematosus in a German shorthaired pointer dog with mycophenolate mofetil. Veterinary Dermatology, 30(4): 350-e102. DOI: <u>https://www.doi.org/10.1111/vde.12747</u>
- Fukushima K, Lappin M, Legare M, and Veir J (2021). A retrospective study of adverse effects of mycophenolate mofetil administration to dogs with immune-mediated disease. Journal of Veterinary Internal Medicine, 35(5): 2215-2221. DOI: <u>https://www.doi.org/10.1111/jvim.16209</u>
- Garelli CJ, Wong NB, Piedra-Mora C, Wrijil LM, Scarglia G, David CN, Almela RM, Robinso NA, and Richmond JM (2021). Shared inflammatory and skin-specific gene signatures reveal common drivers of discoid lupus erythematosus in canines, humans and mice. Current Research in Immunology, 2: 41-51. DOI: <u>https://www.doi.org/10.1016/j.crimmu.2021.03.003</u>
- Gutfreund K, Bienias W, Szewczyk A, and Kaszuba A (2013). Topical calcineurin inhibitors in dermatology. Part I: Properties, method and effectiveness of drug use. Advances in Dermatology and Allergology, 30(3): 165-169. DOI: <u>https://www.doi.org/10.5114/pdia.2013.35619</u>
- Hyun JE, Kang YH, and Hwang CY (2021). Successful treatment of mucocutaneous lupus erythematosus in a dog with prednisolone, mycophenolate mofetil and tacrolimus. Veterinary Sciences, 8(5): 72. DOI: <u>https://www.doi.org/10.3390/vetsci8050072</u>
- Kuhn A and Landmann A (2014). The classification and diagnosis of cutaneous lupus erythematosus. Journal of Autoimmunity, 48-49: 14-19. DOI: <u>https://www.doi.org/10.1016/j.jaut.2014.01.021</u>
- Lecaros-Cornejo C, Lecaros-Cornejo C, and Díaz S (2015). Lupus eritematoso cutáneo canino: Algunas consideraciones acerca de la cercanía humana con los animales [Cutaneous lupus erythematosus in a dog: Reflections on human-animal evolutionary connections]. Revista medica de Chile, 143(3): 405-407. DOI: <u>https://www.doi.org/10.4067/S0034-98872015000300020</u>
- Marín-García PJ and Llobat L (2022). Inheritance of monogenic hereditary skin disease and related canine breeds. Veterinary Sciences, 9(8): 433. DOI: <u>https://www.doi.org/10.3390/vetsci9080433</u>
- Martí-Carvajal AJ, Knight-Madden JM, and Martinez-Zapata MJ (2014). Interventions for treating leg ulcers in people with sickle cell disease. The Cochrane Database of Systematic Reviews, 2014(12): CD008394. DOI: <u>https://www.doi.org/10.1002/14651858.CD008394.pub3</u>
- Nam SM and Maen YS (2019). Wound healing and mucin gene expression of human corneal epithelial cells treated with deproteinized extract of calf blood. Current Eye Research, 44(11): 1181-1188. DOI: https://www.doi.org/10.1080/02713683.2019.1633360
- Olivry T, Linder KE, and Banovic F (2018). Cutaneous lupus erythematosus in dogs: A comprehensive review. BMC veterinary Research, 14(1): 132. DOI: <u>https://www.doi.org/10.1186/s12917-018-1446-8</u>

- Rossi MA, Messenger LM, Linder KE, and Olivry T (2015). Generalized canine discoid lupus erythematosus responsive to tetracycline and niacinamide therapy. Journal of the American Animal Hospital Association, 51(3): 171-175. DOI: <u>https://www.doi.org/10.5326/JAAHA-MS-6116</u>
- Salas EN and Kotschwar JL (2014). Pathology in practice. Exfoliative cutaneous lupus erythematosus in a German Shorthaired Pointer. Journal of the American Veterinary Medical Association, 245(3): 291-293. DOI: https://www.doi.org/10.2460/javma.245.3.291
- Tham HL, Linder KE, and Olivry T (2020). Deep pemphigus (pemphigus vulgaris, pemphigus vegetans and paraneoplastic pemphigus) in dogs, cats and horses: A comprehensive review. BMC Veterinary Research, 16(1): 457. DOI: https://www.doi.org/10.1186/s12917-020-02677-w
- Treeful AE, Coffey EL, and Friedenberg SG (2022). A scoping review of autoantibodies as biomarkers for canine autoimmune disease. Journal of Veterinary Internal Medicine, 36(2): 363-378. DOI: <u>https://www.doi.org/10.1111/jvim.16392</u>
- Zhang YP, Wu J, Han YF, Shi ZR, and Wang L (2017). Pathogenesis of cutaneous lupus erythema associated with and without systemic lupus erythema. Autoimmunity Reviews, 16(7): 735-742. DOI: <u>https://www.doi.org/10.1016/j.autrev.2017.05.009</u>
- Zhelavskyi MM (2021). The role of neutrophil on subclinical mastitis in cows. Polish Journal of Natural Sciences, 36(1): 107-115. Available at: http://www.uwm.edu.pl/polish-journal/sites/default/files/issues/articles/07-zhelavskyi.pdf
- Zhelavskyi MM, Shunin IM, and Midyk SV (2020). Extracellular antibacterial defense mechanisms of neutrophil granulocytes and their role in pathogenesis of pyometra (cases) in cats. Polish Journal of Natural Sciences, 35(3): 363-378. Available at: http://www.uwm.edu.pl/polish-journal/sites/default/files/issues/articles/09-zhelavsky.pdf
- Zhou Z, Corner S, Petersen A, Rosser E, and Noland EL (2021). Clinical presentation, treatment, and outcome in dogs with pemphigus foliaceus with and without vasculopathic lesions: An evaluation of 41 cases. Veterinary Dermatology, 32(5): 503-e139. DOI: <u>https://www.doi.org/10.1111/vde.12996</u>